Elastic, Reticular Fibers



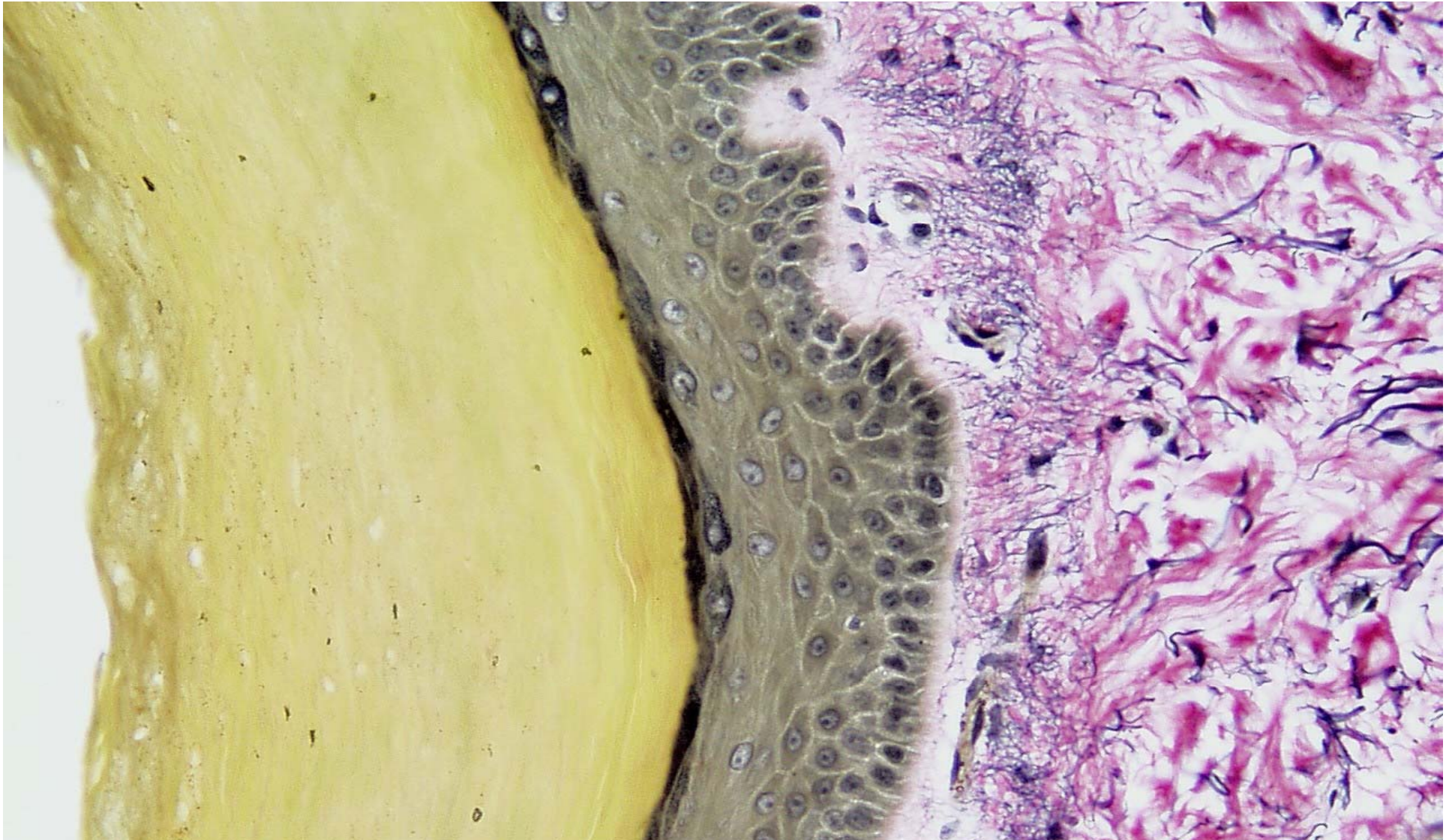

CT



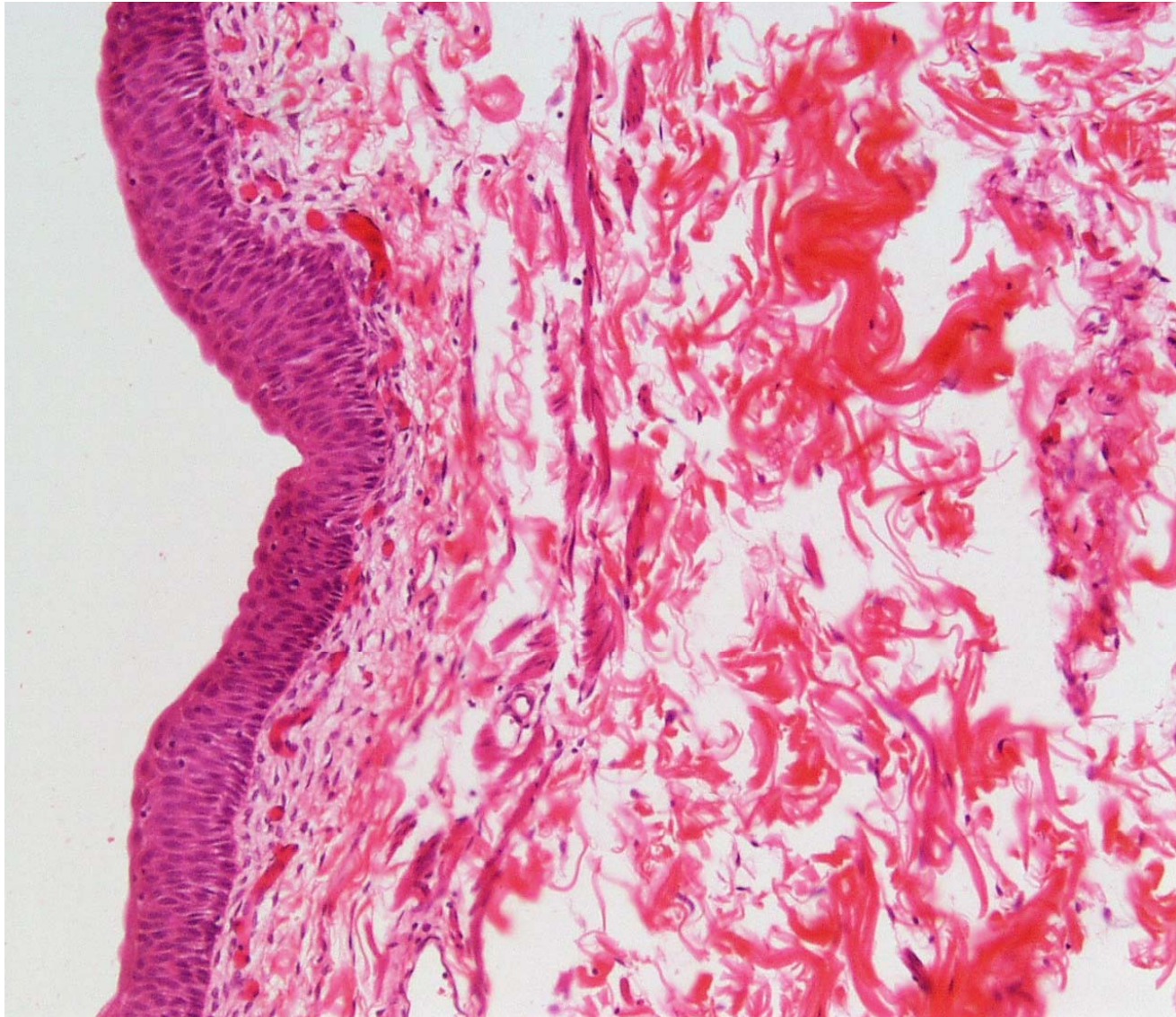

Dense Irregular CT



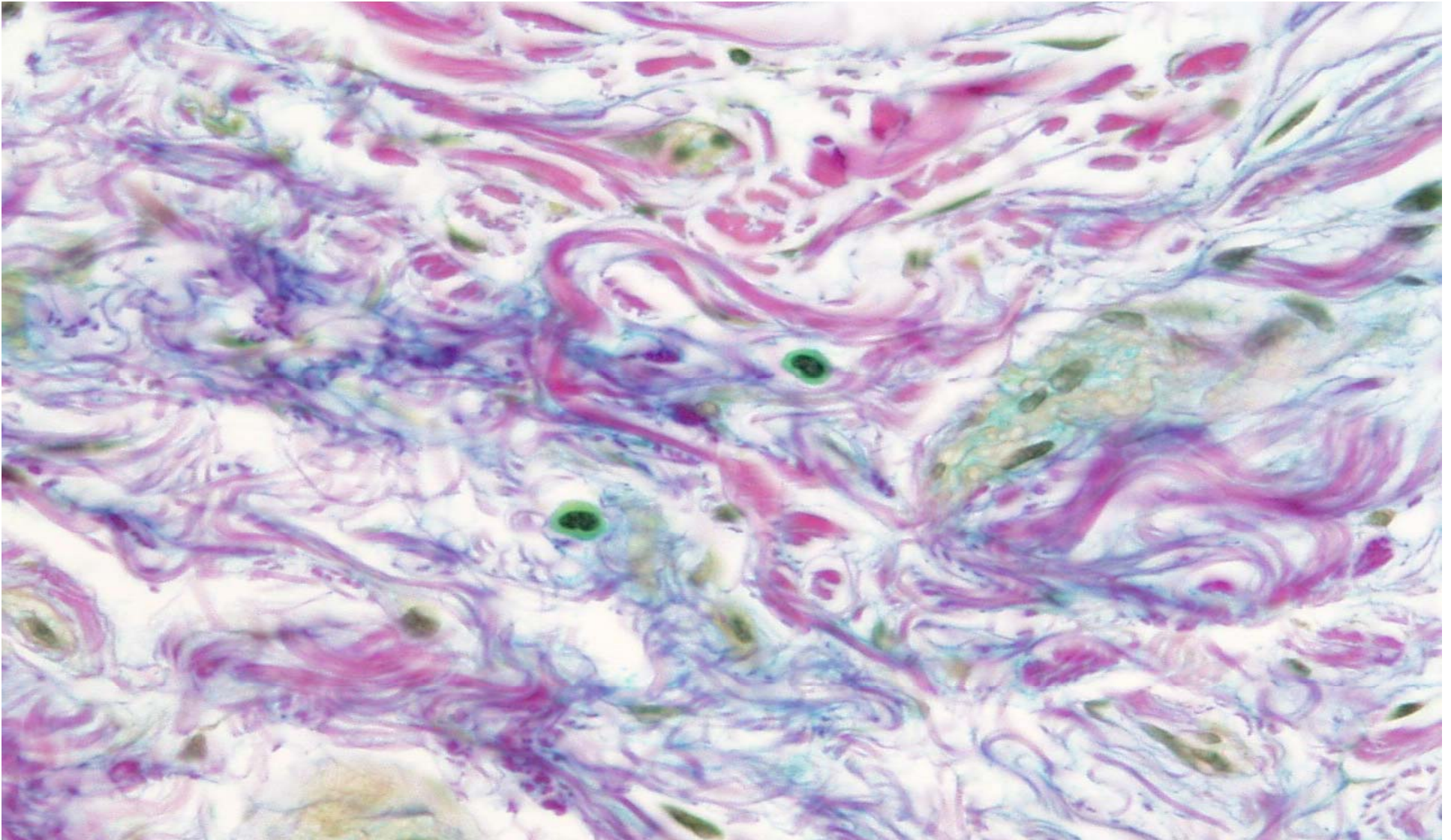

Epididymis Pseudostratified microvilli



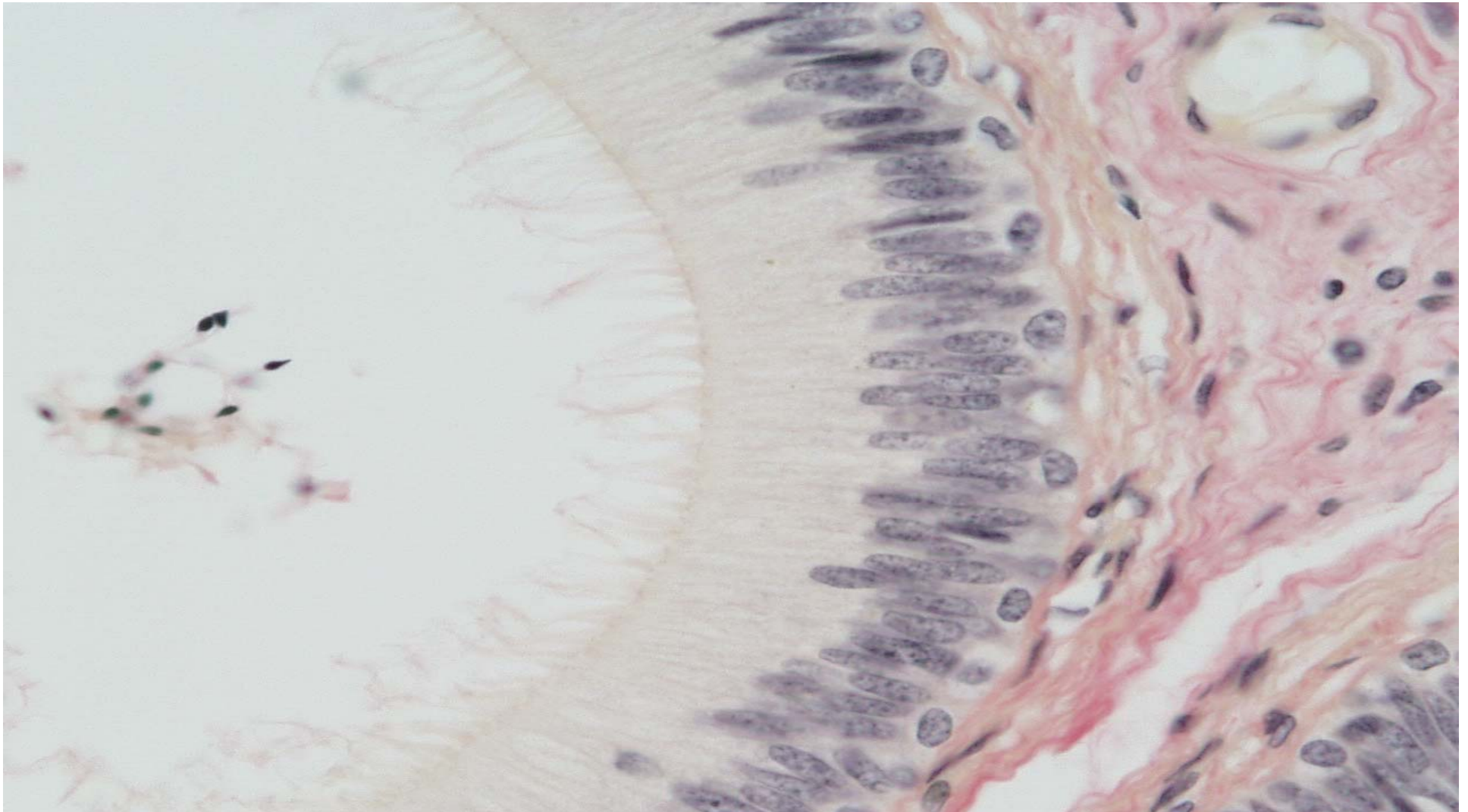

ELASTIC CARTILAGE



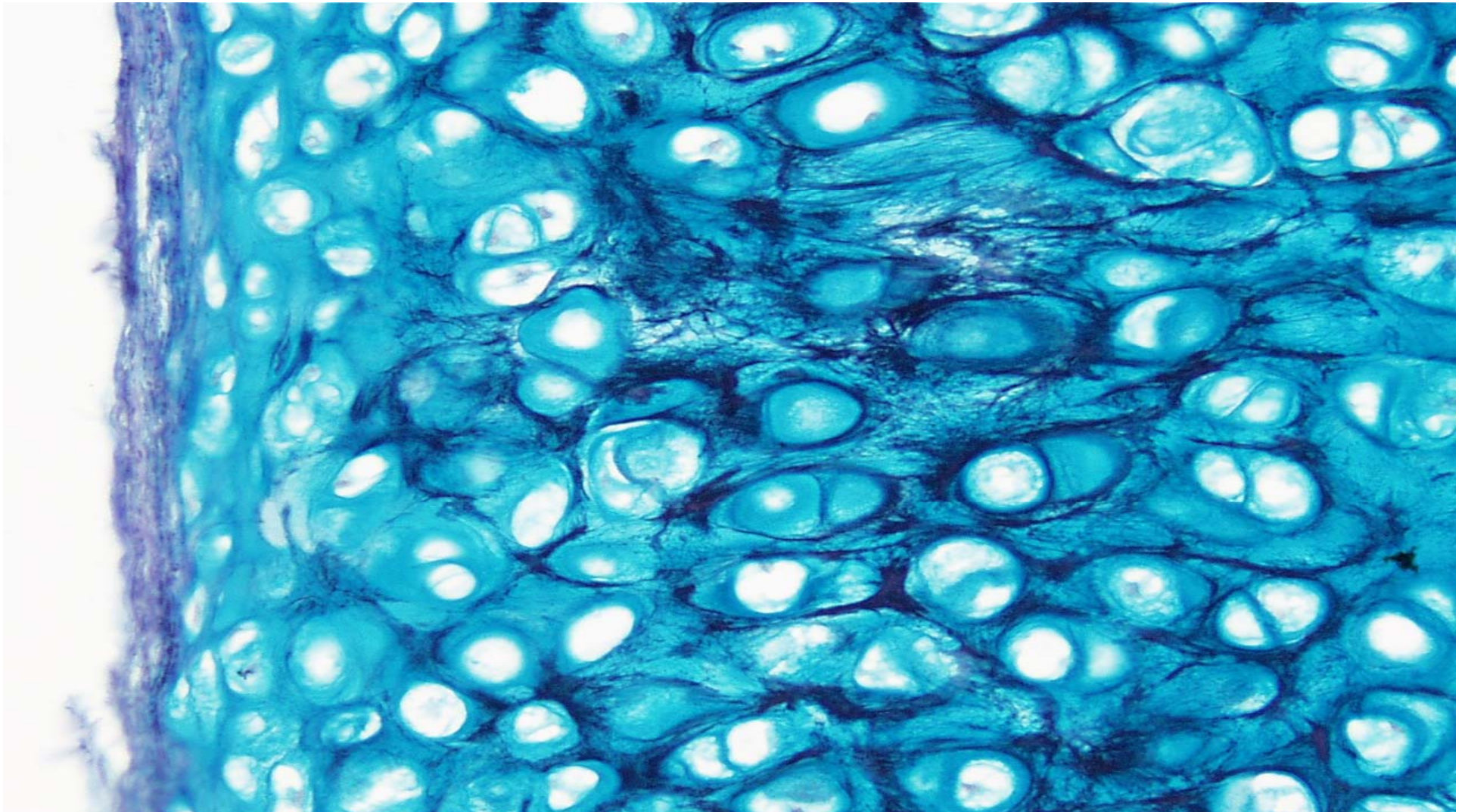

Loose CT

